Hip Anatomy in Femoral Acetabular Impingement

Thaddeus A. Laird MD Saint Mary's Regional Medical Center Director MRI & Musculoskeletal Radiology

There are 70 million people in the United States who are affected by arthritis (4). Hip pain is a common complaint among these patients and it is a diagnostic and therapeutic challenge for physicians.

Recently there has been an explosion of our knowledge and understanding of osteoarthritis and possible treatments for hip pain. Pathologic changes involving the acetabular labrum have increasingly been attributed as a cause for hip pain, but why and how do they occur (11, 14, 19, 20, 27)?

There are 240,000 Total Hip Arthroplasties performed annually in the United States (1). By understanding hip anatomy and pathology we can provide information through imaging to aid in the diagnosis of osteoarthritis of the hip. The goal is to help in the development joint preserving therapies rather than to watch the progression of joint destruction leading to Total Hip Arthoplasty.

Growth and Development

The acetabular cartilage complex is interposed between the ilium, ischium, and the pubis. This complex is composed of epiphyseal growth-plate cartilage adjacent to these bones and articular cartilage around the acetabular cavity. Interstitial growth of the triradiate cartilage leads to expansion and enlargement of the acetabulum (25). Development of the acetabulum and femoral head depends on a located femoral head exerting appropriately directed forces on the acetabulum. Thus the normal development of the hip requires a balanced interaction between the growth of the acetabulum and the femoral head (12). The depth and spherical shape of the acetabular development is based on

Figure 1: Hip Growth

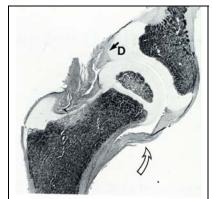

this relationship (12,21,25,37). Soft tissue structures about the hip joint also play an important role in providing joint stability during development of the hip joint. The acetabular labrum contributes from one-fifth to one-half of the socket depth at birth and plays a significant role in the containing the femoral head at birth (37). Disturbances leading to instability result in a spectrum of anatomical variations found in developmental dysplasia of the hip.

The femoral head and the greater trochanter share a common physis up to the age of four. This then separates into two distinct physes. Disturbances of this separation process can result in premature closure, delayed separation, and eccentric closure with abnormalities involving the femoral head, neck, and greater trochanter (21).

Labral Properties

Osteoarthritis of the hip joint has been observed in conjunction with labral tears and degeneration (2, 3, 7, 9, 11, 14, 15, 19, 20). The function of the labrum however has been poorly understood and previously not well established. The labrum is not in a position in the normal adult hip to bear any substantial portion of the joint load. The joint load in the normal adult hip is directed more medially toward the acetabular roof. Therefore any mechanical role for the labrum is quite limited.

The acetabular labrum is soft and conforms to the femoral head. Ferguson (6) proposed that the labrum seals fluid in the intra-articular space preventing contact of the articular cartilage surfaces and produces a uniformly pressurized fluid film lubrication layer. This slows the expression of fluid from the cartilage layers, protecting the cartilage from excess deformation and stress. Loss of this labral seal would therefore result in instant depletion of the film layer leading to increase cartilage stress and deformation (6, 10).

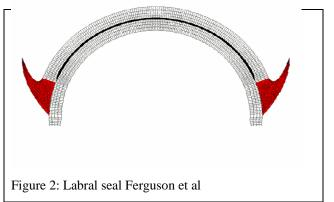

Hip Biomechanics

Articular pressure is determined by the magnitude and direction of force and the size of area that transmits that resultant force. Therefore increased articular pressure from increased weight, deformity, subluxation, or incongruous surfaces leads to decreased articular cartilage resistance and a breakdown in the articular cartilage equilibrium (22,27). This concept of excessive and eccentric axial overloading of the joint has been shown to lead to the development of osteoarthritis in developmental dysplasia of the hip (15). This, however, does not explain osteoarthritis in young patients with normal appearing skeletal structures (7).

We are accustomed to thinking about joint loading and stability when discussing etiologies of osteoarthritis in the knee and hip. However, motion is the other function

we need to consider when considering the etiology of osteoarthritis of the hip (7).

Femoral Acetabular Impingement

So what is impingement and how does it lead to osteoarthritis? Why did it take so long to be recognized?

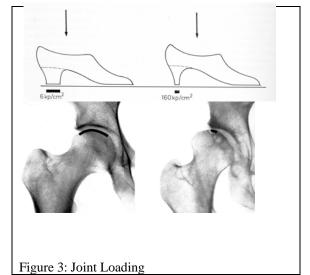

Any osseous stop of joint motion can be called impingement. Impingement is well recognized in the shoulder as a cause of shoulder pain. Impingement in total hip arthroplasty is recognized as a cause for postoperative dislocation, joint dysfunction and component loosening. Impingement was also described as a complication of neck fractures by Ganz in the late 80's, however its relationship to possible articular cartilage damage was not immediately recognized.

Stulberg (33) described variations in femoral head/neck configurations on AP radiographs in young patients with osteoarthritis leading to the term "pistol grip deformity".

The association between OA and variations in the femoral head and neck has also been described in slipped capital femoral epiphysis and Legg-Calve-Perthes Disease, however these did not consider impingement as the process (32, 35).

Goodman (8) described hip impingement, but did not describe its possible pathomechanical relationship to osteoarthritis.

Ganz et al (23) became concerned with impingement as a source of hip pain in patients with progressive osteoarthritis following periacetabular osteotomy. This led to intraoperative observations of a mechanical impingement secondary to anatomical variations of the proximal femur and acetabulum. Based on these clinical experiences, Dr. Ganz and his colleagues (2, 7, 13, 17, 18, 24, 29, 31) proposed the concept of femoral acetabular impingement based on these variations in the morphologic features of the hip resulting in abnormal contact during motion. This abnormal contact results in lesions of the acetabular labrum and adjacent articular cartilage. Early detection of any cartilage abnormalities or labral tears is important when considering surgical therapy. These findings can directly affect the outcome of successful surgery.

There are two basic mechanisms for impingement that are described as Cam Impingement and Pincer Impingement. Cam Impingement

Cam Impingement results from alterations of the femoral head-neck junction. These include loss of femoral head-neck offset such as seen in the pistol grip deformity, SCFE, fracture deformity, and in residual physeal scar formation from late or eccentric closure of the lateral capital epiphysis (7, 13). These nonspherical areas of the femoral head-neck junction occur nearly exclusively in the anterosuperior portion of the femoral neck (30).

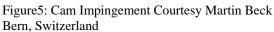

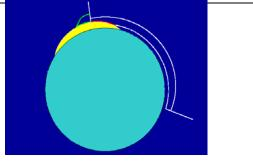

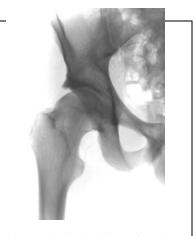

Figure 4: Pistol Grip Deformity

This alteration in the femoral head-neck junction results in an abnormally shaped femoral head with increasing radius that enters into the acetabulum during forceful motion especially with flexion. The shearing forces result in an outside-in abrasion of the acetabular cartilage and avulsion of the labrum (7).

Pincer Impingement

Pincer Impingement is the result of contact between the acetabular rim and femoral head neck junction. The femoral head may be normal and the abutment is secondary to anterior over coverage seen with acetabular retroversion or a deep acetabular socket.

The continued abutment with crushing of the labrum between the acetabulum and the femoral neck leads to degeneration of the labrum with ossification of the acetabular rim resulting in further deepening of the socket and worsening of

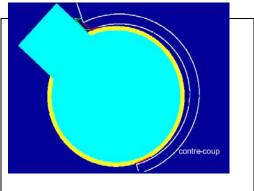

Figure 6: Pincer Impingement Courtesy Martin Beck , Bern, Switzerland

the over coverage. Cartilage damage is along the acetabular rim circumferentially involving a narrow strip. This chronic leverage results in a contre coup posterior acetabular injury with cartilage damage and rim ossification (7).

Pincer Impingement is seen in acetabular retroversion, coxa profunda, and protrusio acetabuli. Acetabular retroversion is best seen on AP radiographs with the "Cross-Over Sign" described by Reynolds*. Coxa Profunda is defined as the fossa acetabularis meets or lies medial to the ilioischial line. Protrusio Acetabuli is defined as the femoral head being medial to the ilioischial line.

Although Cam Impingement has been described as more common in young males and Pincer Impingement as more common in older women, they are less commonly seen as isolated lesions (2).

Bibliography:

1: <u>American Academy of Orthopaedic Surgeons</u>; Orthopaedic statistics Total Hip Replacement 2003

2: <u>Beck M; Kalhor M; Leunig M; Ganz R;</u> Hip morphology influences the pattern of damage to the acetabular cartilage: femoroacetabular impingement as a cause of early osteoarthritis of the hip. J Bone Joint Surg Br - 01-JUL-2005; 87(7): 1012-8

3: <u>Bredella MA, Stoller DW.</u> MR Imaging of Femoroacetabular Impingement. Magn Reson Imaging Clin N Am. 2005 Nov;13(4):653-64

4: <u>Center for Disease Control and Prevention</u>; Prevalence of self-reported arthritis or chronic joint symptoms among adults- United States 2001. JAMA 2002; 288(24):3103-06.

5: <u>Erb RE.</u> Current concepts in imaging the adult hip. Clin Sports Med. 2001 Oct;20(4):661-96. Review.

6: <u>Ferguson SJ</u>, <u>Bryant JT</u>, <u>Ganz R</u>, <u>Ito K</u>. An in vitro investigation of the acetabular labral seal in hip joint mechanics. <u>J Biomech.</u> 2003 Feb;36(2):171-8.

7: <u>Ganz R; Parvizi J; Beck M; Leunig M; Nötzli H; Siebenrock KA;</u> Femoroacetabular impingement: a cause for osteoarthritis of the hip. Clin Orthop Relat Res - 01-DEC-2003(417): 112-20

8: <u>Goodman DA, Feighan JE, Smith AD, Latimer B, Buly RL, Cooperman DR.</u>

Subclinical slipped capital femoral epiphysis. Relationship to osteoarthrosis of the hip. J Bone Joint Surg Am. 1997 Oct;79(10):1489-97. Erratum in: J Bone Joint Surg Am 1999 Apr;81(4):592.

9: <u>Harris WH.</u> Etiology of osteoarthritis of the hip. Clin Orthop Relat Res. 1986 Dec;(213):20-33.

10: <u>Hlavacek M</u>. The influence of the acetabular labrum seal, intact articular superficial zone and synovial fluid thixotropy on squeeze-film lubrication of a spherical synovial joint. <u>J Biomech.</u> 2002 Oct;35(10):1325-35.

11: <u>Hickman JM, Peters CL.</u> Hip pain in the young adult: diagnosis and treatment of disorders of the acetabular labrum and acetabular dysplasia.Am J Orthop. 2001 Jun;30(6):459-67. Review

12: <u>IY Ok</u>; Acetabular remodeling after reduction developmental dysplasia of the hip. Journal of Orthopaedic Surgery 2004;12(1):1-3

13: <u>Ito K, Minka MA 2nd, Leunig M, Werlen S, Ganz R.</u> Femoroacetabular impingement and the cam-effect. A MRI-based quantitative anatomical study of the femoral head-neck offset. J Bone Joint Surg Br. 2001 Mar;83(2):171-6.

14: <u>Ito K; Leunig M; Ganz R;</u> Histopathologic features of the acetabular labrum in femoroacetabular impingement. Clin Orthop Relat Res - 01-DEC-2004(429): 262-71
15: <u>Klaue K, Durnin CW, Ganz R.</u> The acetabular rim syndrome. A clinical presentation of dysplasia of the hip.J Bone Joint Surg Br. 1991 May;73(3):423-9. Review.

16: Leunig M, Casillas MM, Hamlet M, Hersche O, Notzli H, Slongo T, Ganz R. Slipped capital femoral epiphysis: early mechanical damage to the acetabular cartilage by a prominent femoral metaphysis. Acta Orthop Scand. 2000 Aug;71(4):370-5.

17: <u>Leunig M, Ganz R.</u> [Femoroacetabular impingement. A common cause of hip complaints leading to arthrosis] Unfallchirurg - 01-JAN-2005; 108(1): 9-10, 12-7

18: <u>Leunig M; Beck M; Kalhor M; Kim YJ; Werlen S; Ganz R;</u> Fibrocystic changes at anterosuperior femoral neck: prevalence in hips with femoroacetabular impingement. Radiology - 01-JUL-2005; 236(1): 237-46

19: <u>Leunig M; Beck M; Woo A; Dora C; Kerboull M; Ganz R;</u> Acetabular rim degeneration: a constant finding in the aged hip. Clin Orthop Relat Res - 01-AUG-2003(413): 201-7

20: <u>McCarthy JC, Noble PC, Schuck MR, Wright J, Lee J.</u> The Otto E. Aufranc Award: The role of labral lesions to development of early degenerative hip disease. Clin Orthop. 2001 Dec;(393):25-37.

21: <u>Morgan JD</u>, <u>Somerville EW</u>. Normal and abnormal growth at the upper end of the femur. J Bone Joint Surg Br. 1960 May;42-B:264-72.

22: <u>Murray RO.</u> The aetiology of primary osteoarthritis of the hip. Br J Radiol. 1965 Nov;38(455):810-24.

23: Myers SR, Eijer H, Ganz R.Anterior femoroacetabular impingement after periacetabular osteotomy. Clin Orthop. 1999 Jun;(363):93-9

24: <u>Notzli HP, Wyss TF, Stoecklin CH, Schmid MR, Treiber K, Hodler J.</u> The contour of the femoral head-neck junction as a predictor for the risk of anterior impingement. J Bone Joint Surg Br. 2002 May;84(4):556-60.

25: <u>Ponseti IV.</u> Growth and development of the acetabulum in the normal child. Anatomical, histological, and roentgenographic studies. J Bone Joint Surg Am. 1978 Jul;60(5):575-85.

26: <u>Rab GT.</u> The geometry of slipped capital femoral epiphysis: implications for movement, impingement, and corrective osteotomy. J Pediatr Orthop. 1999 Jul-Aug;19(4):419-24.

27: <u>Seldes RM, Tan V, Hunt J, Katz M, Winiarsky R, Fitzgerald RH Jr.</u> Anatomy, histologic features, and vascularity of the adult acetabular labrum. Clin Orthop. 2001 Jan;(382):232-40.

28: <u>Siebenrock KA; Kalbermatten DF; Ganz R;</u> Effect of pelvic tilt on acetabular retroversion: a study of pelves from cadavers. Clin Orthop Relat Res - 01-FEB-2003(407): 241-8

29: <u>Siebenrock KA; Schoeniger R; Ganz R;</u> Anterior femoro-acetabular impingement due to acetabular retroversion. Treatment with periacetabular osteotomy. J Bone Joint Surg Am - 01-FEB-2003; 85-A(2): 278-86

30: <u>Siebenrock KA, Wahab KH, Werlen S, Kalhor M, Leunig M, Ganz R.</u> Abnormal extension of the femoral head epiphysis as a cause of cam impingement. Clin Orthop Relat Res. 2004 Jan;(418):54-60.

31: <u>Strehl A, Ganz R.</u> Anterior femoroacetabular impingement after healed femoral neck fractures] Unfallchirurg - 01-APR-2005; 108(4): 263-73

32: <u>Stulberg SD, Cooperman DR, Wallensten R.</u> The natural history of Legg-Calve-Perthes disease. J Bone Joint Surg Am. 1981 Sep;63(7):1095-108.

33: <u>Stulberg SD, Cordell LD, Harris WH, et al:</u> Unrecognized Childhood Hip Disease: A Major Cause of Idiopathic Osteoarthritis of the Hip. The Hip. Proceedings of the Third Meeting of the Hip Society. The C.V. Mosby Company, Saint Louis 212-228, 1975.
34: Tanzer M, Noiseux N. Osseous abnormalities and early osteoarthritis: the role of hip

impingement. Clin Orthop Relat Res. 2004 Dec;(429):170-7.

35: <u>Tonnis D, Heinecke A.</u> Acetabular and femoral anteversion: relationship with osteoarthritis of the hip. J Bone Joint Surg Am. 1999 Dec;81(12):1747-70. Review. **36:** Wagner S; Hofstetter W; Chiquet M; Mainil-Varlet P; Stauffer E; Ganz R;

<u>Siebenrock KA</u>; Early osteoarthritic changes of human femoral head cartilage subsequent to femoro-acetabular impingement. Osteoarthritis Cartilage - 01-JUL-2003; 11(7): 508-18

37: <u>Walker JM.</u> Histological study of the fetal development of the human acetabulum and labrum: significance in congenital hip disease. Yale J Biol Med. 1981 Jul-Aug;54(4):255-63.

38: <u>Kassarjian, A; Yoon, S; Belzile, E; Connolly, S; Millis, M; Palmer, W;</u> Triad of MR arthrographic findings in patients with cam-type femoroacetabular impingement. Radiology 2005;236:588-592.