QuickTimeTM and a TIFF (Uncompressed) decompresso are needed to see this picture.

NCI Thyroid FNA Conference

"Atypia" in Thyroid
Virginia A. LiVolsi, MD
Professor of Pathology
UPENN Medical Center, Philadelphia, PA

"Atypia"

- Architectural
 - Papillary
 - Follicular
 - Microfollicles
 - Solid
 - Trabecular

"Atypia"

Architectural

69-year-old woman with 3 cm complex nodule Euthyroid Ultrasound guided FNA

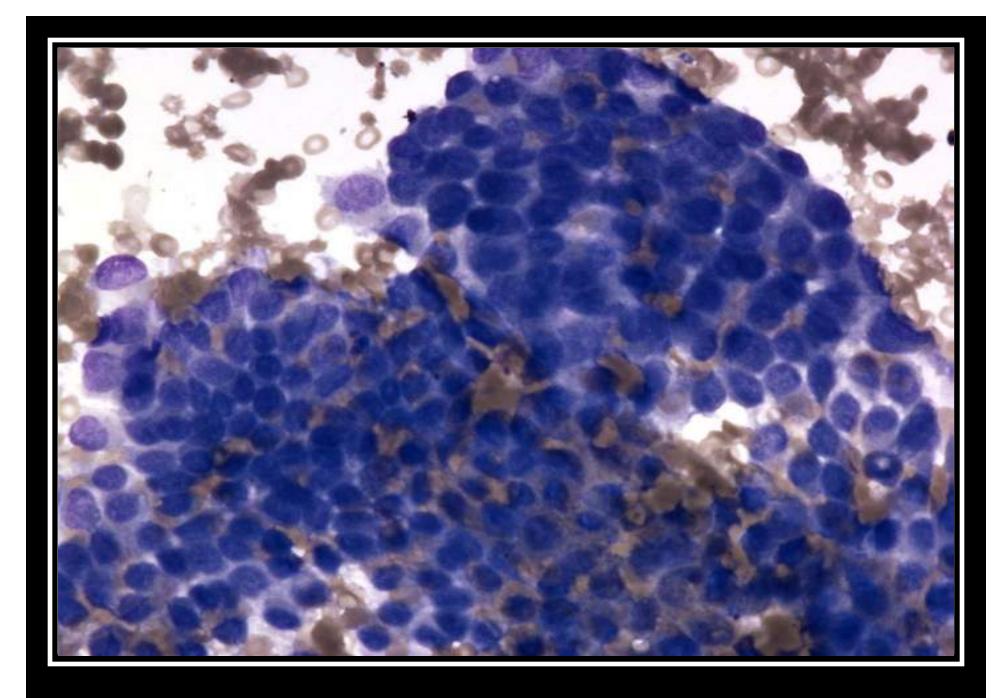

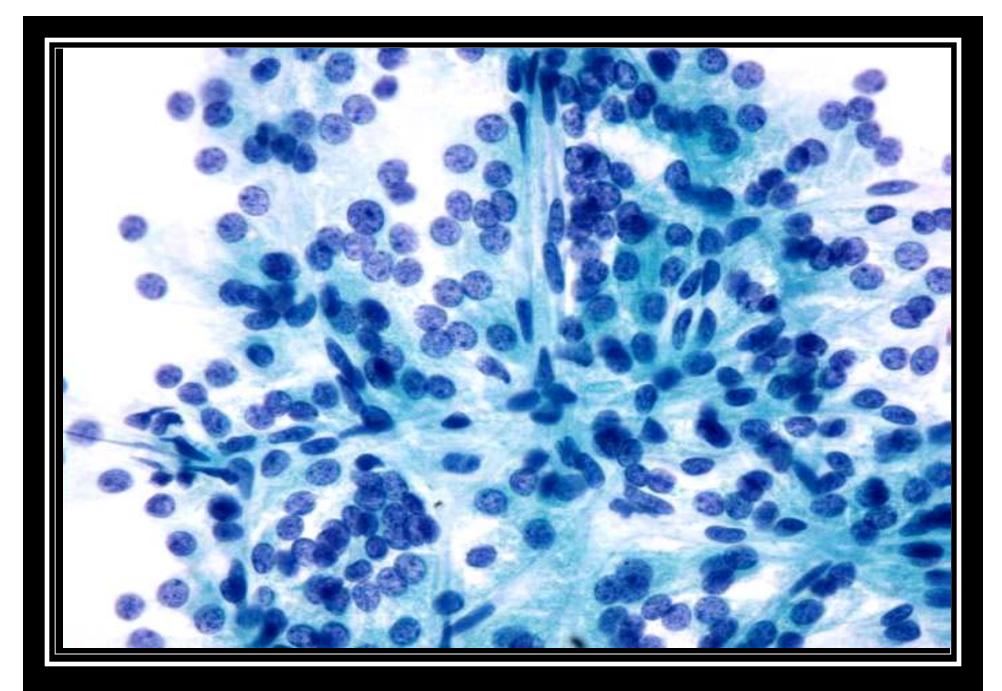

Cytologic Diagnosis

Suspicious for Papillary Thyroid

Carcinoma



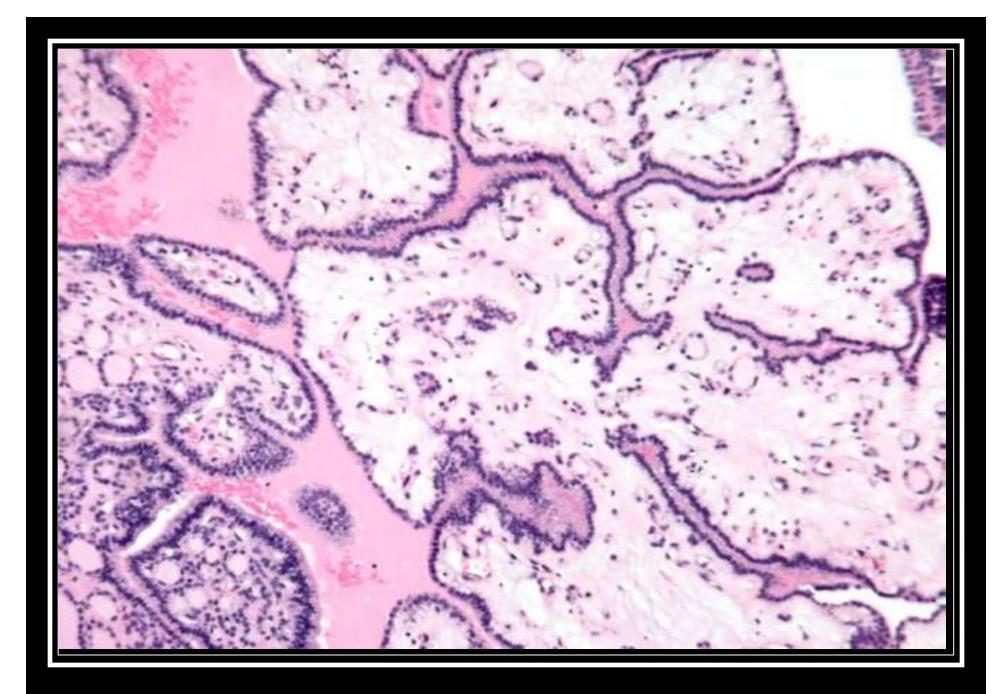

ATYPIA

- Reparative/Regenerative-e.g. gastric ulcer
- Inflammatory----e.g. IBD
- Neoplastic-----e.g. obvious

ENDOCRINE ATYPIA

"Atypia"

- Cytological atypia
 - Nuclear pleomorphism
 - Nuclear membrane irregularity
 - Nucleoli
 - Other

- NUCLEI
 - Enlarged
 - Hyperchromatic
 - Bizarre (shapes, outlines)
 - Smudgy







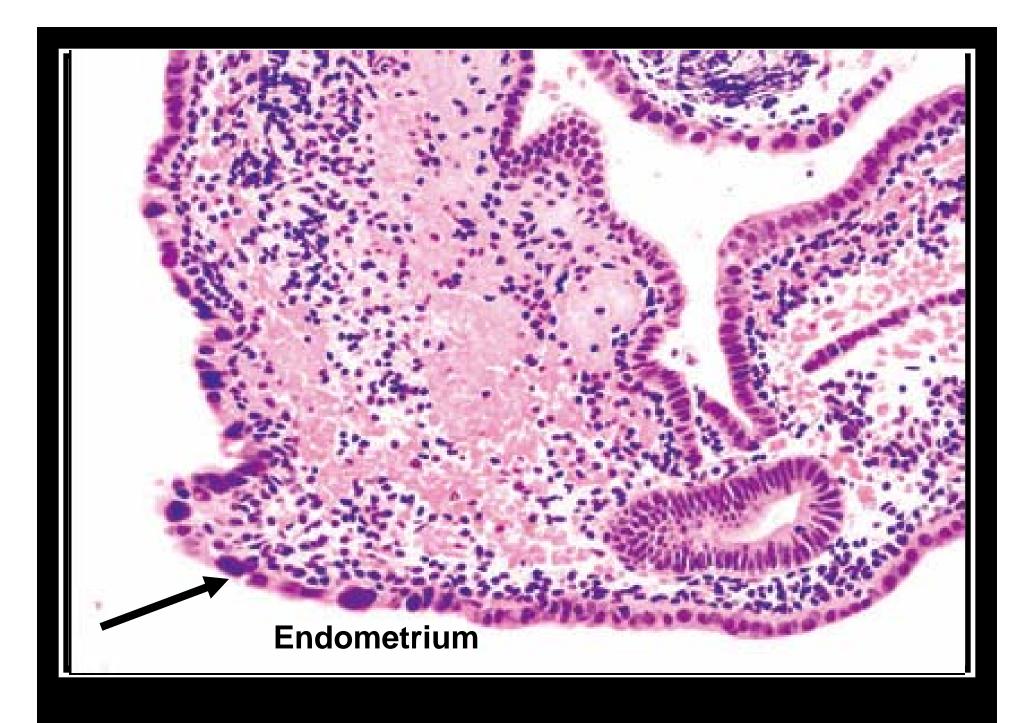

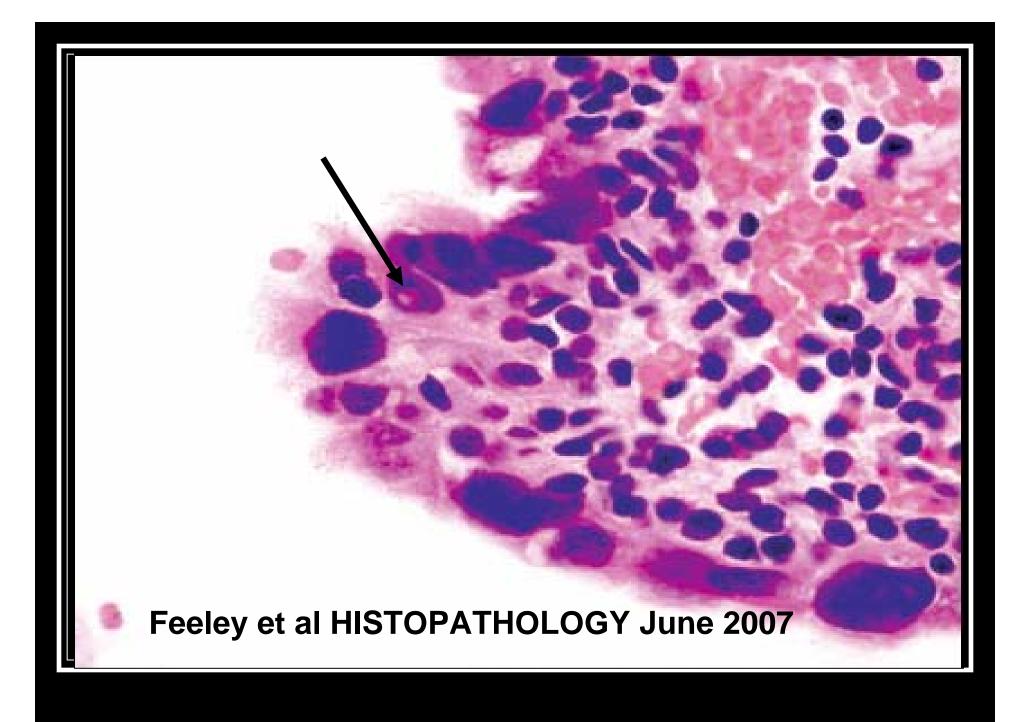

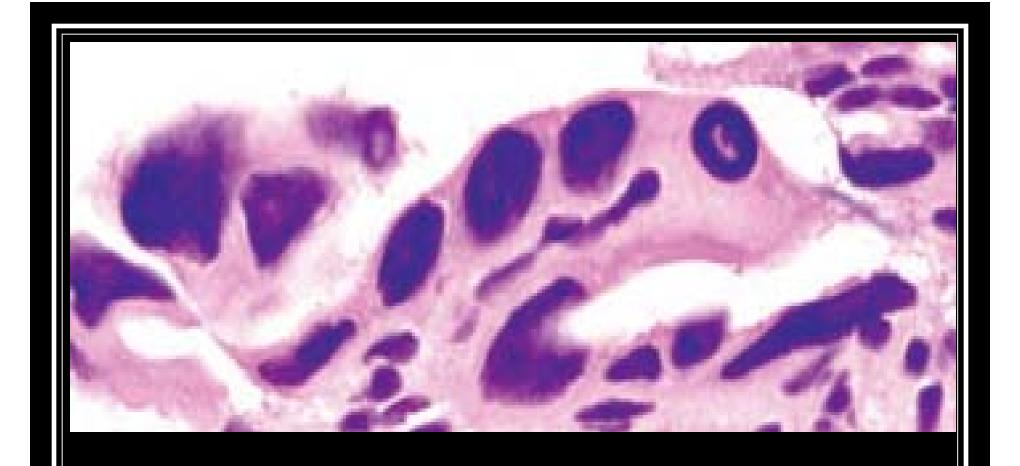

HISTOPATHOLOGY June 2007 ENDOMETRIUM

- Examples:
 - Symplastic leiomyoma
 - Bizarre stromal cells in vaginal polyps, nasal polyps, oral polyps

Feeley et al (Histopathology June 2007)

- Some Hormonally related (Progestins in uterus)
- Some degenerative
- Some metaplastic
- Many inflammatory

Feeley 2007

- Cells begin to proliferate (stimulus ? Hormonal)
- Proliferation stops (stuck in S phase of cycle)
- DNA synthesis continues but mitosis does not occur
- Nucleomegaly, hyperchromatism

ATYPIA

- THYROID
 - DEGENERATIVE
 - HURTHLE CELLS
 - DRUG INDUCED
 - AUTOIMMUNE
 - GENETIC
 - NEOPLASTIC

Nodular goiter
64 y o woman
on thyroid
hormone

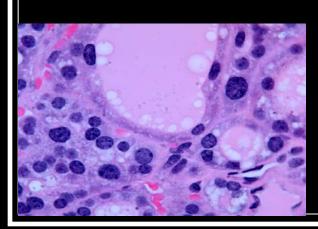

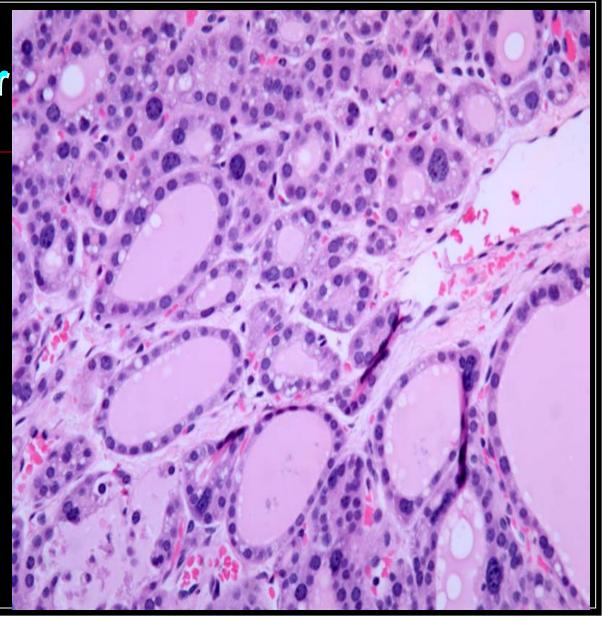

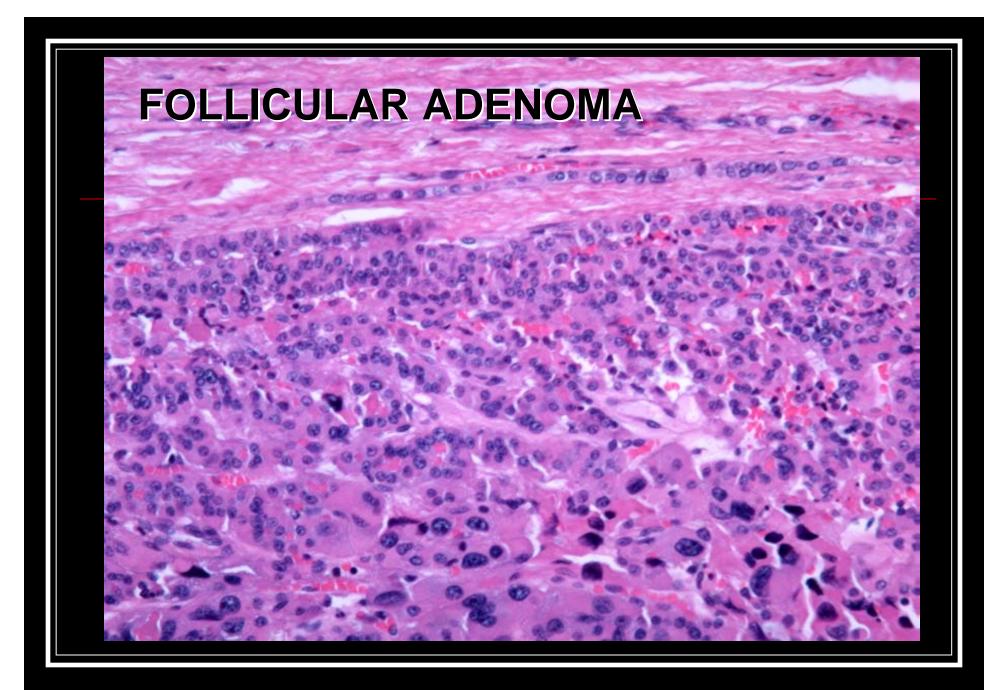

FOCAL AREAS IN ADENOMATOUS NODULES



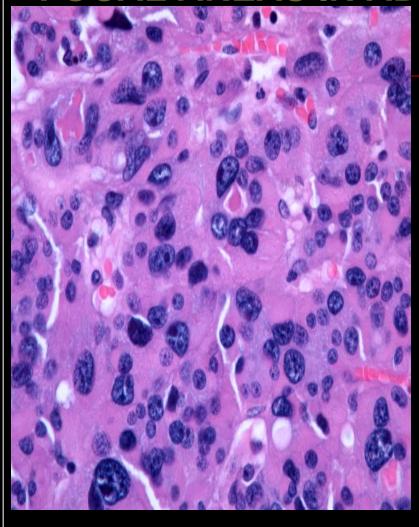

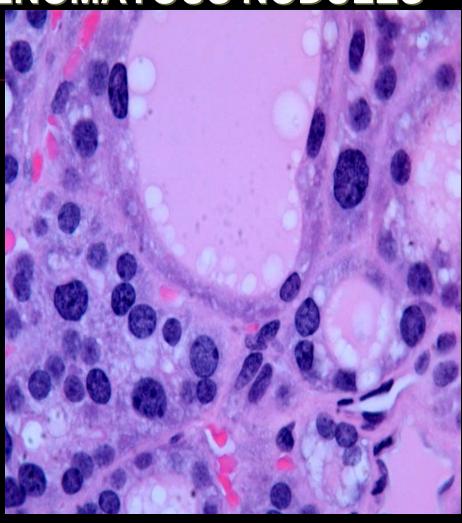

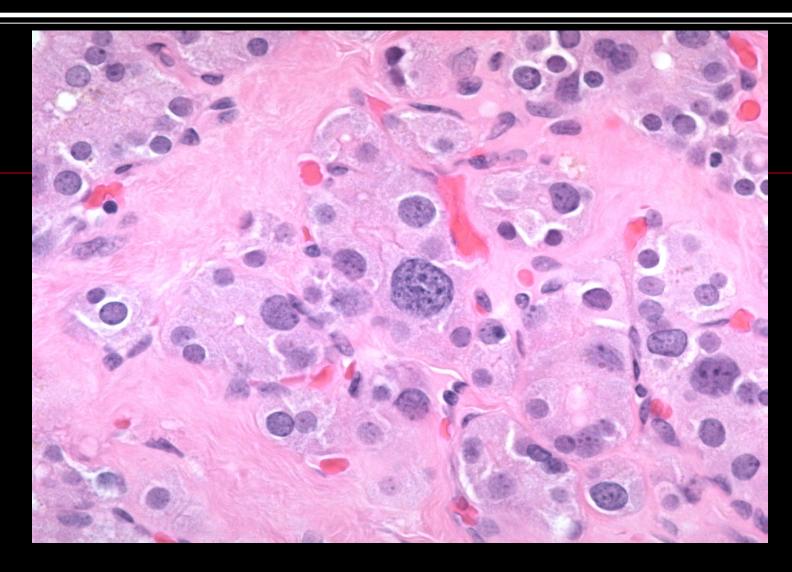

TREATED GRAVES'

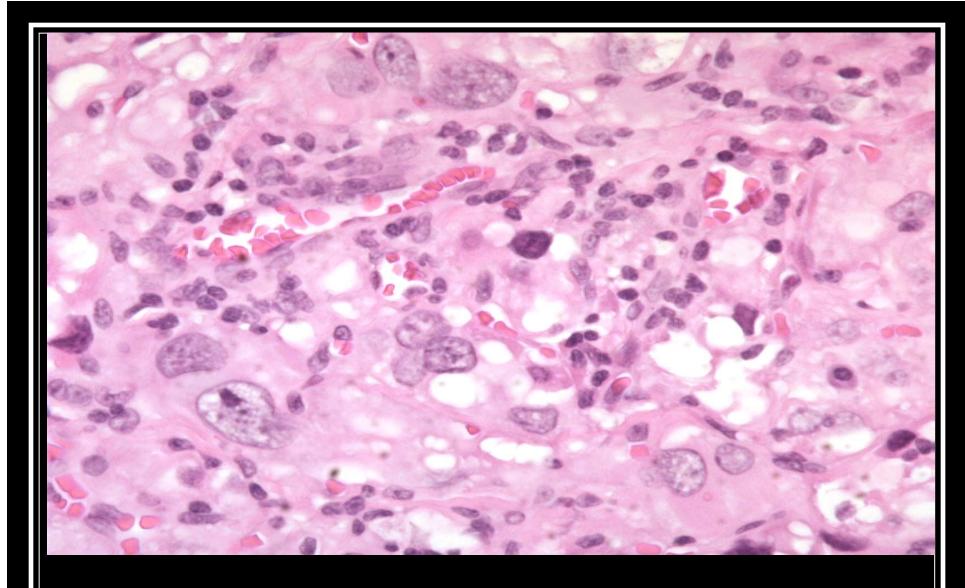

ATROPHIC GLAND POST RAI-GRAVES'



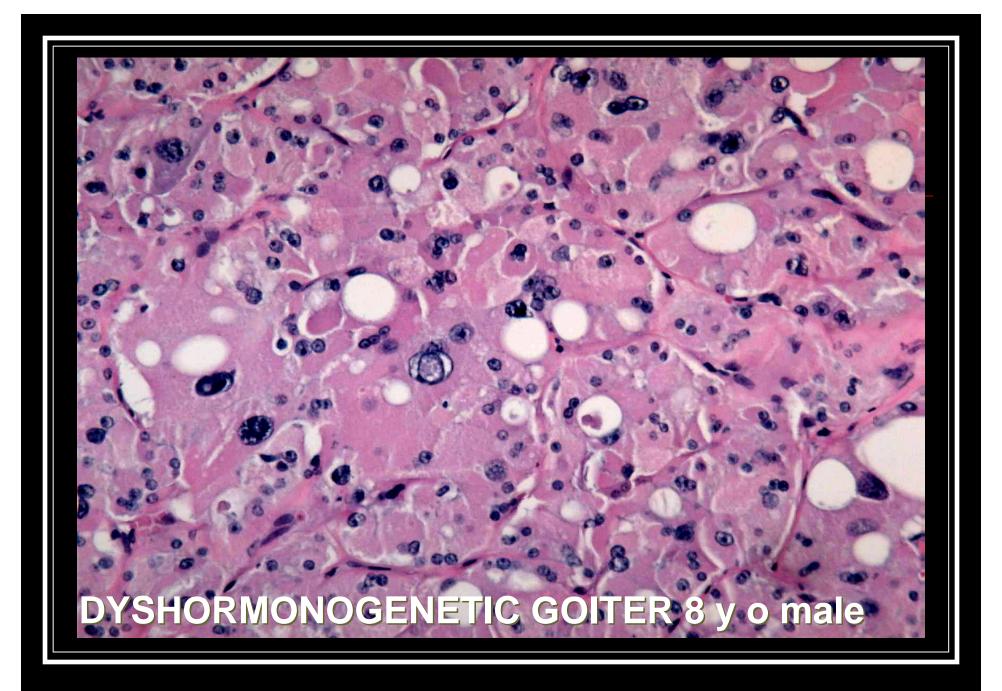

Autoimmune Atypia

- 40-year-old woman with ill-defined left thyroid nodule
- History of lymphocytic thyroiditis
- Ultrasound guided FNA
- FNA diagnosis Papillary thyroid carcinoma





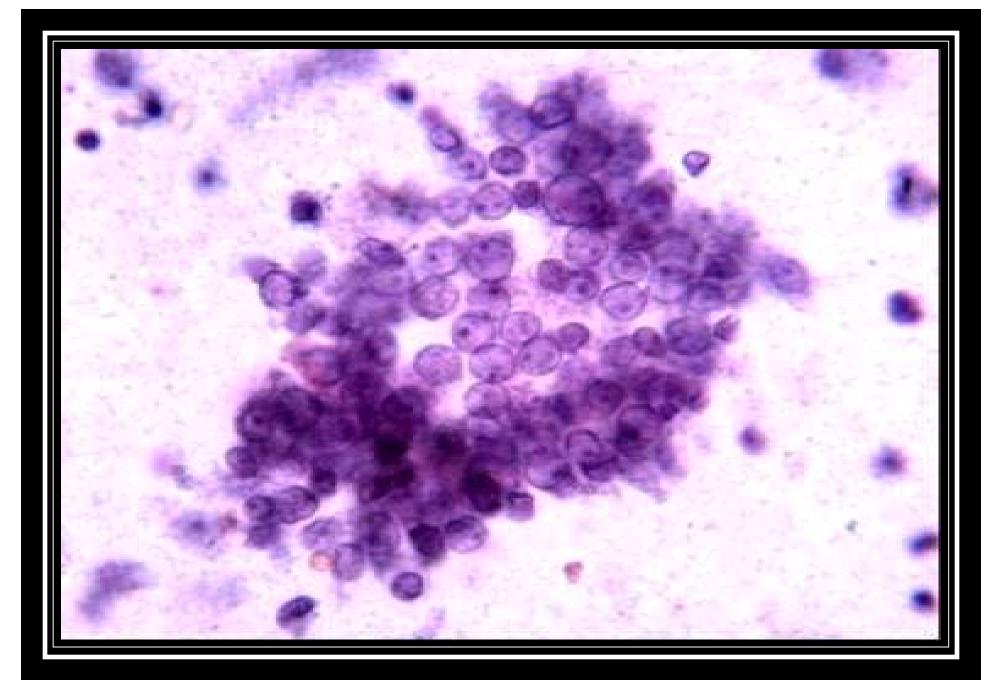

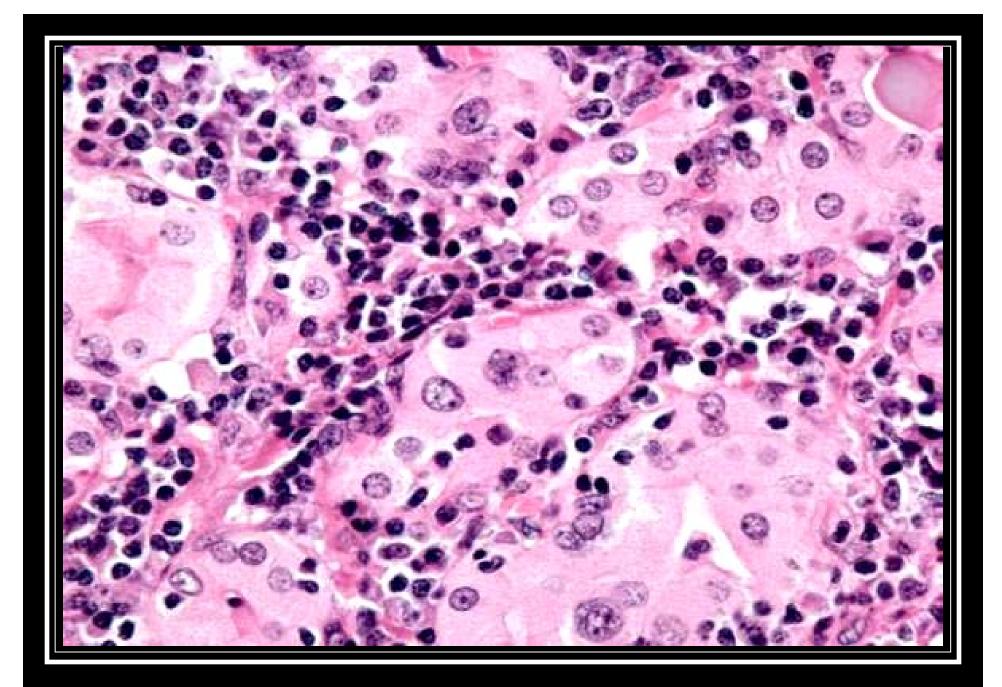

ATYPIA

- PARATHYROID
 - THE MORE ATYPIA, THE MORE BENIGN.
 - (Schantz and Castleman 1970)
 - Although the rare parathyroid carcinoma can have atypia, usually they show blandness and uniformity

ATYPIA

- ADRENAL
 - CORTEX AND MEDULLA
 - COMMON IN BENIGN LESIONS (AS WELL AS MALIGNANT ONES)
 - ISOLATED FINDING DOES NOT EQUAL MALIGNANCY

"Atypia"

- Nuclear
 - Pleomorphism ENDOCRINE TYPE
 - Suspicious for papillary carcinoma