Manual Therapy Techniques for the Lower Extremities

4-Corners OIG

LCDR Joseph Strunce PT, DSc, OCS, FAAOMPT

Knee Techniques

- > Flexion
 - Supine, Grades IV (neutral, IR, and ER)
- > Extension
 - Supine, Grade II III(neutral, varus, valgus)
 - Supine, Grade IV (neutral, varus, valgus)

- > Tibio-Femoral
 - Supine AP/PA, Grade IV
- Patello-Femoral
 - Caudal and Cephalad
 - Caudal in Knee Flexion
 - Medial and Lateral
- > Tibio-Fibular
 - Prone PA, Grades I IV
 - Fibular head manipulation

Knee Flexion – Supine Grade IV (neutral / IR / ER)



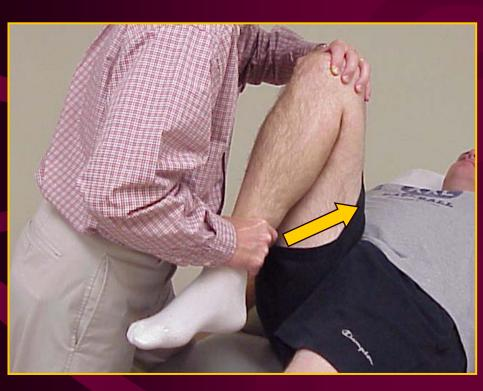

> Patient position

 Supine, hip flexed to 90° and knee allowed to fully flex

> Therapist position

- Proximal hand: supports the knee joint.
- Distal hand: Grasp the ankle; fingers at medial malleolus and thumb at the lateral malleolus.

➤ Mobilization technique

- Flexion: Apply graded mobilization into further flexion.
- Flexion with IR: Use distal hand to medially rotate the tibia. Apply mobilization force into flexion and abduction.
- Flexion with ER: Use distal hand to laterally rotate the tibia. Apply mobilization force into flexion and adduction.

Knee Extension — Grades II — III (neutral / varus / valgus)



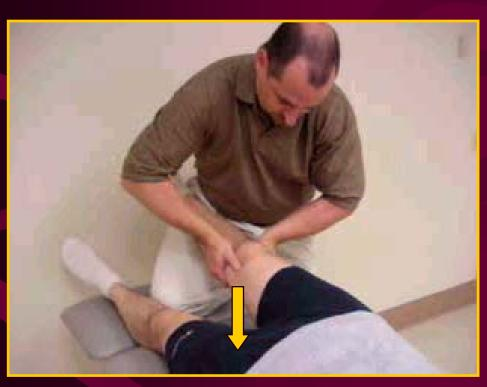

- > Patient position
 - Supine, knee in extension
- > Therapist position
 - Knee and leg on the plinth with patient's heel resting on your thigh adjacent to ASIS.
 - Hands placed on medial and lateral tibial or femoral condyles; forearms at right angles to leg.
- ➤ Mobilization technique
 - Extension: Apply graded mobilization into extension by raising and lowering knee through a distance of about 5-6".
 - Extension w/ Varus: Use medial hand to apply a varus stress to the knee joint throughout range.
 - Extension w/ Valgus: Use lateral hand to apply a valgus stress to the knee joint throughout range.

Knee Extension – Grades IV (neutral / varus / valgus)



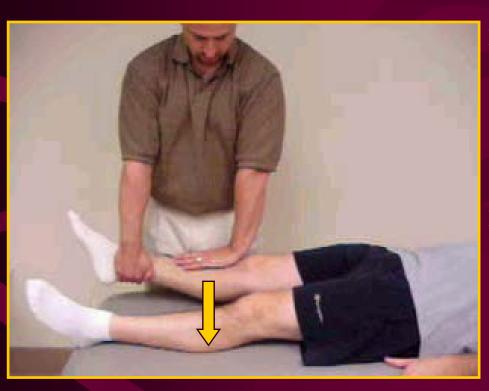

- > Patient position
 - Supine, knee in extension
- Therapist position
 - Distal hand: Grasp the patient's ankle, holding the heel a few inches above the plinth.
 - Proximal hand: Place heel of hand over the tibial tuberosity, fingers pointing distally.
- Mobilization technique
 - Extension: Apply small-amplitude mobilization into extension using an AP force with proximal arm.
 - Extension w/ Varus: Position proximal hand over medial tibial plateau to impart ext/varus force.
 - Extension w/ Valgus: Grip ankle with supinated forearm. Position proximal hand over lateral tibial plateau to impart ext/valgus force.

Tibio-Femoral AP / PA – Supine Grade IV



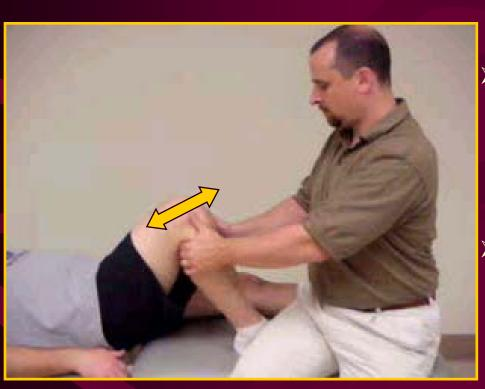

> Patient position

 Supine, knee flexed to about 70° with foot resting on plinth

> Therapist position

- Sitting on plinth with patient's foot under the thigh for stabilization.
- Thenar eminence of both hands over tibial condyles, while fingers wrap posteriorly into the popliteal fossa.

Mobilization technique

- Graded anteroposterior mobilizations produced by pushing on the proximal tibia (posterior drawer test).
- Graded posteroanterior mobilizations produced by pulling on the proximal tibia (anterior drawer test).

Patello-Femoral Mobs — (Caudal and Cephalad)







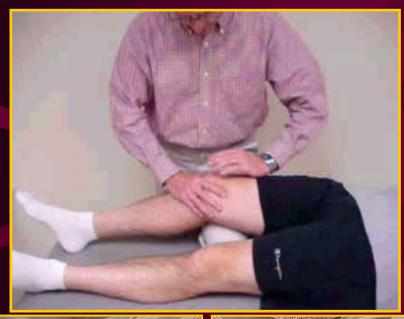

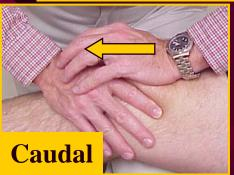

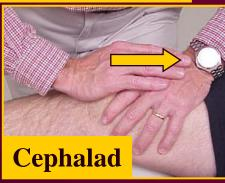

> Patient position

Supine with knee slightly flexed over your thigh

> Therapist position

- Place one knee and leg in a kneeling position on the plinth.
- Bottom hand (guide hand): Holds the medial and lateral patella with the thumb and index finger.
- Top hand (mobilizing hand): Cups the inferior or superior pole of the patella into the heel of hand.

➤ Mobilization technique

- Use different hand positions to apply graded caudal or cephalad mobilization (see insets)
- Bottom hand can be used to decompress the PF joint (pincher motion) or add more compression during treatment.

Patello-Femoral Mobs — (Caudal with Flexion Progression)



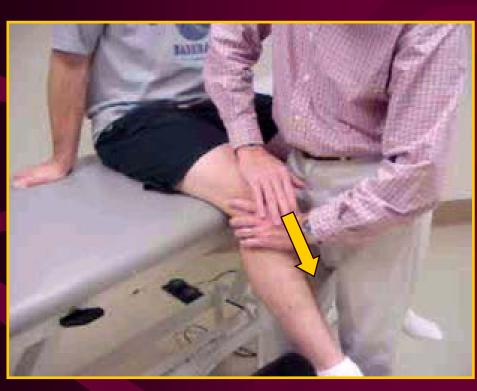

Patient position

- Sitting on edge of plinth with knee flexed and heel supported on chair or therapist's leg
- Therapist position
 - Bottom hand (guide hand): Holds the medial and lateral patella with the thumb and index finger.
 - Top hand (mobilizing hand): Cups the superior pole of the patella into the heel of hand.
- Mobilization technique
 - Apply graded caudal mobilization with the top hand.
 - Vary amount of knee flexion for progression of technique
 - Bottom hand can be used to decompress the PF joint (pincher motion) or add more compression during treatment.

Patello-Femoral Mobs — (Medial and Lateral)



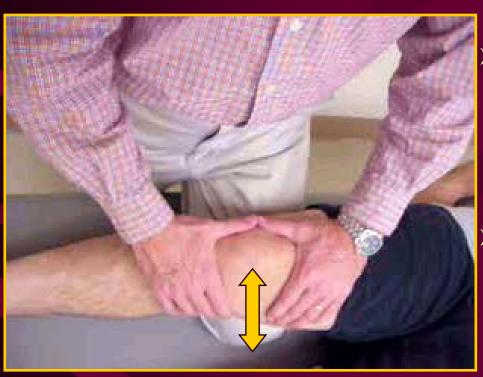

> Patient position

Supine with knee slightly flexed over your thigh

> Therapist position

- Medial glides: Both thumb pads on lateral border of patella; fingers around medial knee.
- <u>Lateral glides</u>: Both index fingers on medial border of patella; thumbs around lateral knee.

➤ Mobilization technique

- Medial glides: Apply a graded medially directed mobilization by pushing on the patella with your thumbs.
- <u>Lateral glides</u>: Apply a graded laterally directed mobilization by pulling on the patella with your index fingers.

Tibio-Fibular PA – Prone Grade I – IV



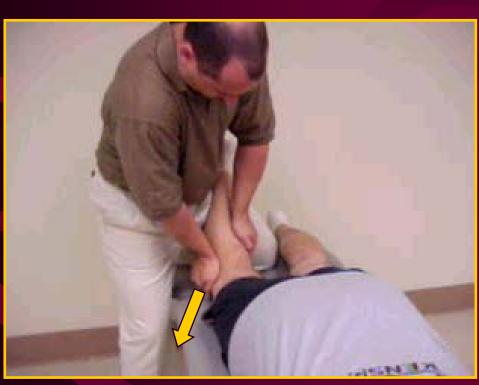

> Patient position

 Prone with knee flexed about 30° and leg supported on your thigh

> Therapist position

- Position one knee on table to support the patient's leg.
- Distal hand: Grasps the patient's medial calf to stabilize the lower leg.
- Proximal hand: Position the heel of hand or thenar eminence over the posterior fibular head

Mobilization technique

- Use your arm to apply graded mobilizations in a posteroanterior direction.
- May use both thumbs over the posterior fibular head for gentle mobilization forces (grades I – II).

Fibular Head Manipulation – Supine Grade V





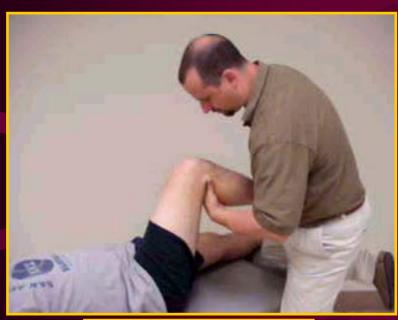

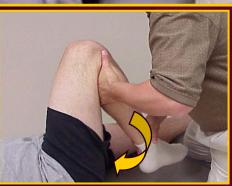

- > Patient position
 - Supine with knee flexed
- > Therapist position
 - Proximal hand: Grasps the posterior proximal tibia just medial to fibular head. Move soft tissue laterally until 2nd MP joint is against posterior fibular head
 - Distal hand: Serves as the movement hand by grasping the distal tibia
- Mobilization technique
 - Rotate the tibia into ER with your movement hand and take up slack into knee flexion
 - Engage barrier and apply Grade V mobilization (HVLA thrust)